

EFFECT OF NEONATAL EXPOSURE OF MONOSODIUM GLUTAMATE IN KIDNEY OF ALBINO MICE – A HISTOLOGICAL STUDY

Bhattacharya T¹, Ghosh SK²

¹Department of Anatomy, Medical College Kolkata, India, ²Department of Anatomy, Nepal Medical College Teaching Hospital, Kathmandu, Nepal

ABSTRACT

Monosodium Glutamate (MSG) is a commonly used food additive. Scientists have found that MSG has toxic effects in several tissues and organs like neurons, liver, testes, ovary, kidneys etc due to oxidative stress both after exposure in neonatal period as well as in adult animal models. Although various reports have suggested that MSG has damaging effect in kidneys only few histological studies are available. This study was done to observe any histological changes in kidneys of albino mice after neonatal exposure with MSG. Study showed significant changes in weight and volume of kidneys in gross morphology. Increased urinary space and dilatation of proximal convoluted tubules (PCT) and distal convoluted tubules (DCT) were constant finding in experimental animals. There were loss of luminal microvilli and reduced height of lining cells of both PCT and DCT.

KEYWORDS

Monosodium Glutamate (MSG), proximal convoluted tubules (PCT), distal convoluted tubules (DCT), glomerulus

CORRESPONDING AUTHOR

Dr. Tapati Bhattacharya,
Associate Professor,
Department of Anatomy, Medical College Kolkata
88 College Street, India, Pin: 700073,
Email : dk11.das@gmail.com

INTRODUCTION

Monosodium Glutamate (MSG) is a commonly used food additive since ancient time. Its taste sensation is called savoury¹ MSG is an essential amino acid present in many of our food and food products. It acts on glutamate receptors and act as neurotransmitters in neurones of CNS.² Solomon³ has mentioned that MSG in lowest dose of 0.3–1 gm per day in human has toxic effects. Animal studies demonstrated neonatal MSG consumption caused obesity along with Insulin resistance and reduced glucose tolerance in later life of rodents.⁴ In a placebo control study using MSG dose ranging from 57 – 150 mg/kg was resulted in muscle pain and change in mechanical sensitivity in human.⁵ Scientists have reported high dose of MSG 75 gms per kg in human elevates systolic blood pressure.⁶ Both animal model and human studies have shown that use of MSG had toxic effects on reproductive system. It causes distinguishable necrotic changes in the endometrial and myometrial layers of uterus.⁷ Administration of MSG at a dose of 2 mg/gm of body weight during various perinatal period of life leads to reduction in sperm count, reduced serum testosterone level in addition to atrophied seminiferous tubules in adult male rats compared to control animals.⁸ Scientist claimed that the degenerative process is due to enhanced oxidative stress and increased lipid peroxidation in cell.⁸ MSG induces kidney damage from oxidative stress and decrease elimination of free radicals in cells.⁷

The association between dietary factors including MSG and risk of kidney disease has been hypothesized in human studies. Kidneys are highly sensitive to ischaemic and other toxic chemicals.⁹ Though many adverse effects on different organs including kidneys had been reported, histological observations are scarce.

Purpose of this study is to see histological changes if any in kidneys after neonatal exposure of MSG in albino mice, sacrificing on 75th day. The observations were compared with that of findings in control animals. The study period spanned approximately for one year from 2007 to 2008. Ethical approval was obtained from Institutional review committee.

MATERIALS AND METHODS

It is an experimental study conducted in Mahatma Gandhi Institute of Medical Sciences (MGIMS). The study period spanned approximately for one year from 2007 to 2008. This study was undertaken to see histological changes if any in kidney after neonatal exposure of MSG in albino mice sacrificing on 75th day. The observations were compared with findings in control animals. Preparation of MSG solution for injection: 4 gram MSG crystals were dissolved in 100 ml of distilled water. Thus 0.05 ml solution contained 2 mg of MSG and the strength of the solution was 4%. Fresh preparations were used after filtration just before subcutaneous injection for every batch of mice. Distilled water was used in control animal.

Twenty Five albino mice pups bred in MGIMS, India

were given subcutaneous injection of MSG solution at a dose of 2 mg per gram of body weight on 3rd, 5th, 7th, 9th and 11th day postnatal.^{10,11} The dose was calculated for individual pups according to their weight each time. Similarly 25 pups were taken as control and injected with distilled water. The volume of distilled water was calculated as per weight of pup like that of experimental animals. The pups were sacrificed on 75th day postnatal by injecting Thiopentone Na in a dose of 0.005 mg/gm of body weight intraperitoneally after proper dilution with distilled water.¹² Abdominal cavity was opened with incision on whole pup and then the pups were subsequently immersed in 10% formalin solution. After 48 hrs. kidneys were dissected and weight and volume (by water displacement method) of each kidney was recorded and subsequently processed for paraffin embedding and sectioning (5 micron thick). Sections were stained with Haematoxylin and Eosin, Masson's Trichrome stain and finally examined under light microscope.

RESULTS

General Observation:

Initially the food intake by experimental animals increased resulting in gain in weight (Fig 4) but later on the animals were drowsy and showed less interest in food and by 75th day both control and experimental group showed similar weight (Fig. 5). It was observed that volume and weight of kidney in experimental group were less compared to that of control group (Fig. 6 & 7). When the animals were sacrificed on 75th day, mean volume of kidneys were 0.17 ml. in control group whereas that of experimental group was 0.158 ml. Mean weight of kidneys in control group was 171.62 mg whereas in experimental group it was 148.60 mg (Table 1 & 2).

Histological Observation:

Control Animal:

Both H and E and Masson's trichrome stained section of kidney of control animal showed normal histological features. Cortical part of kidney showed renal corpuscles, proximal and distal convoluted tubules. Parietal wall of renal corpuscles were lined by simple squamous epithelium. Podocytes were not seen clearly. Both vascular pole and macula densa adjoining DCT could be seen lined by tall cuboidal cells with irregular margin possibly due to presence of microvilli; the lumen of different tubules of PCT were very narrow lined by tall cells (Fig 1).

Experimental animal:

The histological features of the experimental group of animals showed some degenerative changes in renal cortex. Renal corpuscles were larger with increased urinary glomerular space. At vascular pole macula densa could be seen (Fig 2). Many PCT & DCT showed dilatation and lining cells were smaller when compared with that of control. The tubules were separated from each other due to oedema in the interstitial space (Fig 3). No fibrosis was seen. Glomerular cells were few and some vacuoles were

Table 1: Volume and weight of kidney of Control animal.

Maximum volume of kidney in ml.	Minimum volume of kidney in ml.	Mean volume of kidney in ml.	Maximum weight of kidney in mg.	Minimum weight of kidney in mg.	Mean weight of kidney in mg.
0.2	0.16	0.17	220	153	171.62

Table 2: Volume and weight of kidney of Experimental animal.

Maximum volume of kidney in ml.	Minimum volume of kidney in ml.	Mean volume of kidney in ml.	Maximum weight of kidney in mg.	Minimum weight of kidney in mg.	Mean weight of kidney in mg.
0.19	0.11	0.158	200	121	148.60

seen in it. Masson's trichrome stained section showed less connective tissue in interstitial spaces compared to that of kidney of control animals (Fig. 3).

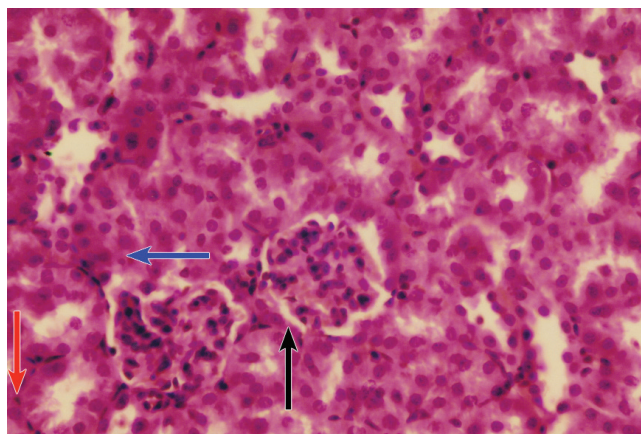

Fig. 1: Microphotograph of a section of kidney of control animal showing (glomeruli on black arrow, PCT blue arrow and DCT red arrow) PCT were lined by tall cuboidal cells resulting in narrow lumen (H/E X 400)

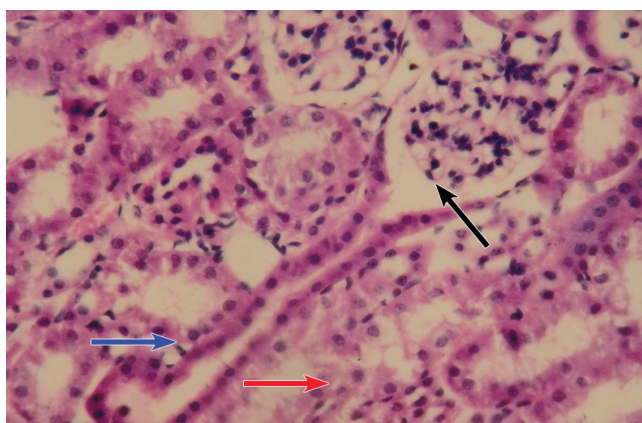

Fig. 2: Microphotograph of a section of kidney of experimental animal showing enlarged renal corpuscles (black arrow), increased urinary space with features of degeneration vacuolisation (red arrow) in wall of PCT (blue arrow) (H/E X 400)

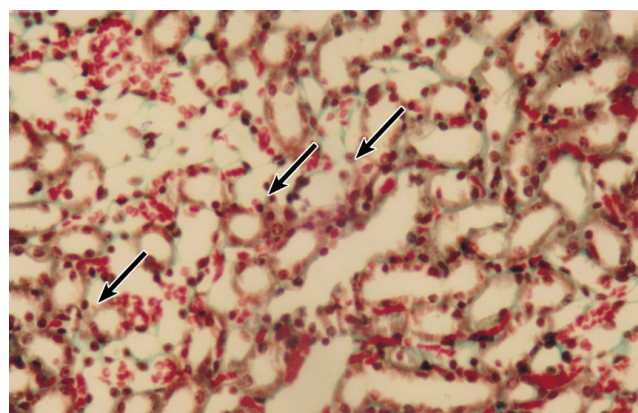

Fig. 3: Microphotograph of a section of kidney of experimental animal showing dilated tubules (Masson's trichrome stain; X 400)

DISCUSSION

Emerging evidence suggest that MSG had been implicated as toxic to various organs including kidneys.^{2,13} Different mechanism has been postulated for renal damage due to MSG.⁹ Obesity and leastless behaviour though not related to renal toxicity were constant findings. Others have also noted such behavioral changes.¹⁴ The mice is an usual experimental animal and neonatal mice had been used because they have not yet developed blood brain barrier.^{14,15}

The dose schedule used was similar to some other workers,¹⁰ but they have used rats as an experimental animal. In the present study gross observation showed initial weight gain and larger intake of food with subsequent loss of interest in food and decreased weight in experimental group (Fig. 4 & 5). We have not found any comparable literature. Loss of interest in food intake was possibly due to neuropathic changes as suggested by other researcher.¹⁶⁻¹⁷ Our finding of smaller kidney (Fig. 6 and 7) has been supported by others.^{8,14} We had not found any interstitial fibrosis, though literature is available referring to interstitial fibrosis of renal parenchyma. In the present study we found an

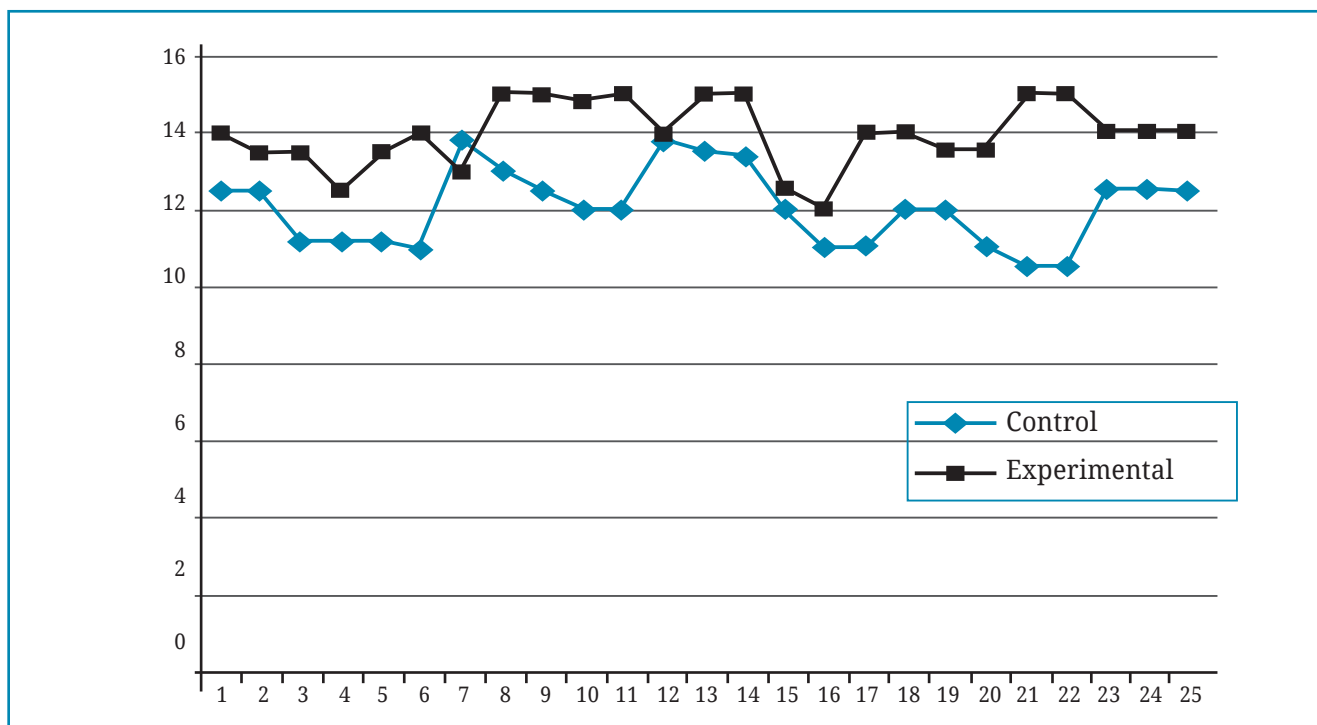

Fig. 4: Showing difference in weight of control and experimental mice on 28th day. (Comparison of weight of control and experimental mice on 28th day)

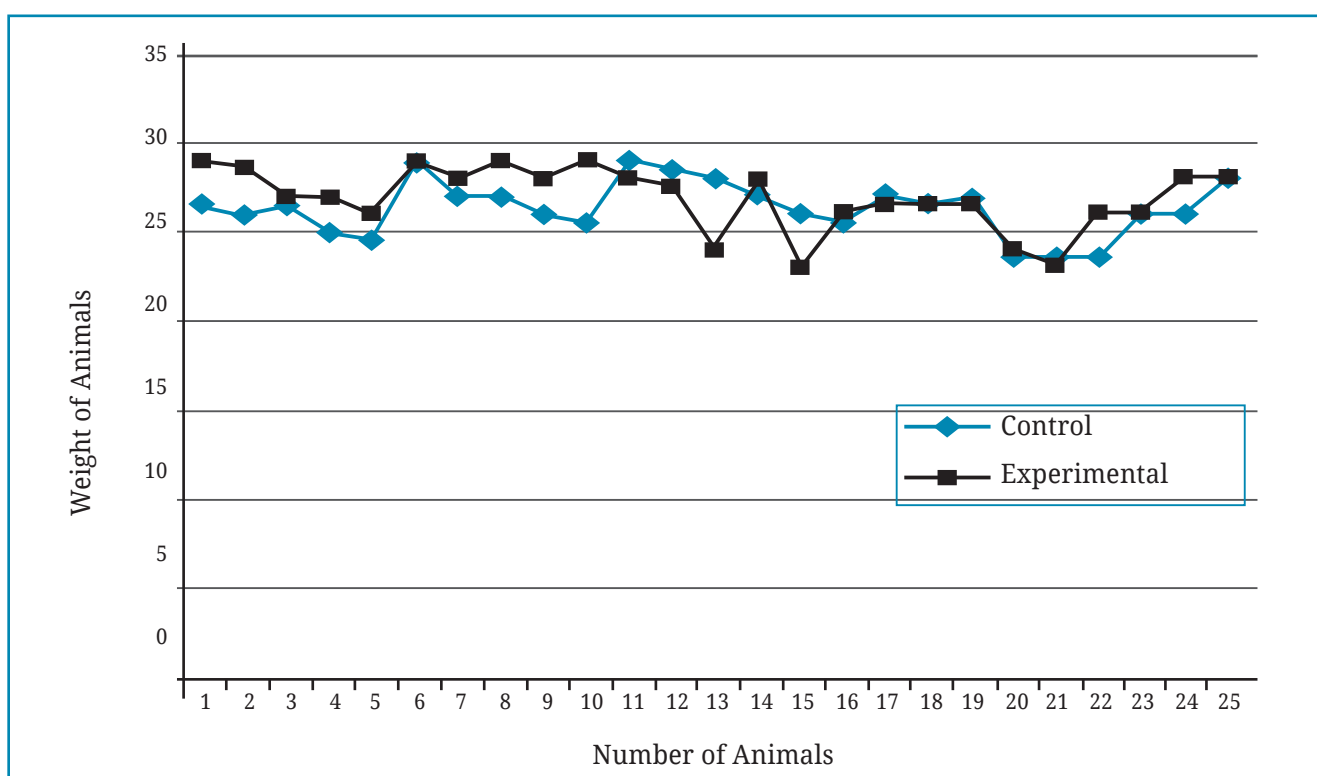

Fig. 5: Showing difference in weight of control and experimental mice on 75th day. Comparison of Weight of Control and Experimental Mice on 75th day

increased urinary space in experimental group not reported in any other literature. Workers have referred increased cellularity of glomerulus,² which was contrary to our observations. It seems the number of cells of glomeruli are less; possibly due to vacuolation of interstitial space leading to increased

glomerular size. We have not found any infiltration of inflammatory cells as reported.⁹ Hence it can be commented that histological changes were due to toxic effects but not due to inflammation. We have found patchy dilatation of renal tubules of both PCT & DCT. (Fig. 3) Others have found degeneration

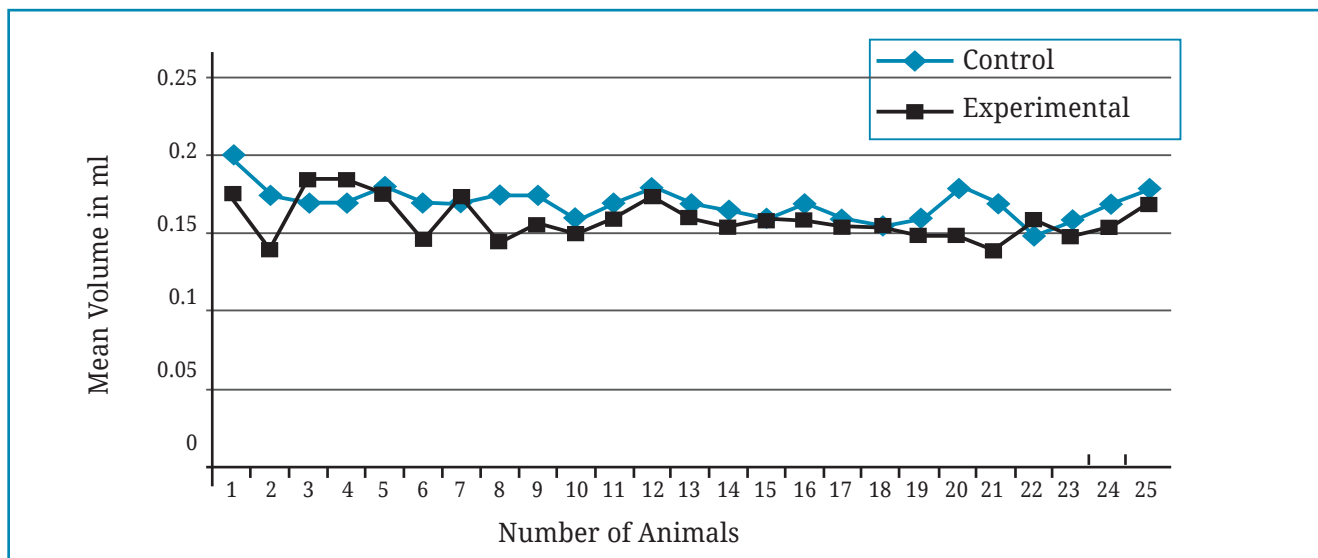

Fig. 6: Comparison of Volume of Kidney of control and Experimental Mice on 28th day.

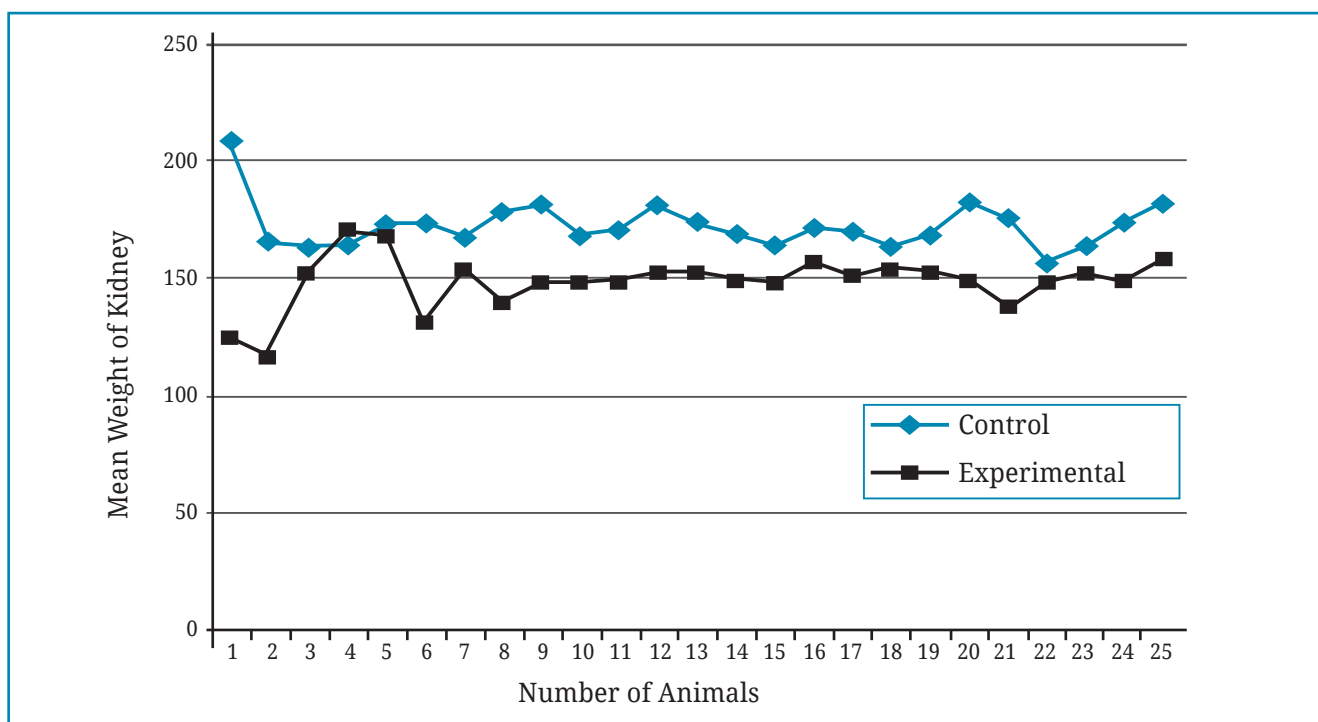

Fig. 7: Comparison of Weight of Kidney of control and Experimental Mice on 75th day.

of cells of tubules which might have caused the dilated appearance of tubules. Some other workers⁹ have reported interstitial fibrosis and in a review suggested an increased hydronephrotic changes in MSG treated rats. We could not comment on oedema of tubular cells as suggested.¹⁸ In the present study the dose schedule was similar to daily intake of MSG through food in adult human. Difficult to explain these distinct findings among these MSG treated animals but individual factors and diet could have played a role. Sharma⁹ also commented on dose and duration of MSG exposure are vital factors to nephrotoxic effects. As such processes of direct and indirect disturbances of renal cell energy metabolism will result in cell injury and acute renal insufficiency.

In conclusion, the result of this case control study suggested that following prenatal exposure to MSG, a long term damaging effect of MSG on kidneys. The effect of the drug seem to be due to oxidative stress and decrease elimination of free radicals in MSG treated animals. It cannot be predicted what will be the effect of MSG in human kidney. Since renal structure and function in mice and human are similar, hence same results are expected in human too, though higher dose may be necessary. Finally it is recommended that MSG be considered as potentially toxic substance for kidneys of mammalian tissue and hence its long time use should be avoided.

Table 3: Growth Records of control animal

Sr. No.	Sex	Wt (gm) on day 28	Wt (gm) on day 75	Sr. No.	Sex	Wt (gm) on day 28	Wt (gm) on day 75
1	M	12.5	26.5	14	M	13.4	27
2	M	12.5	26	15	F	12	26
3	F	11.2	26.5	16	M	11	25.5
4	F	11.2	25	17	M	11	27
5	F	11.2	24.5	18	M	12	26.5
6	M	11	29	19	M	12	26.8
7	M	13.8	27	20	F	11	23.5
8	M	13	27	21	F	10.5	23.5
9	M	12.5	26	22	F	10.5	23.5
10	F	12	25.5	23	F	12.5	26
11	M	12	29	24	F	12.5	26
12	M	13.8	28.5	25	M	12.4	28
13	M	13.5	28				

Table 4: Growth records of experimental animals

Sr. No.	Sex	Wt (gm) on day 28	Wt (gm) on day 75	Sr. No.	Sex	Wt (gm) on day 28	Wt (gm) on day 75
1	M	14	29	14	M	15	28
2	M	13.5	28.7	15	F	12.5	23
3	M	13.5	27	16	M	12	26
4	M	12.5	27	17	F	14	26.5
5	M	13.5	26.1	18	F	14	26.5
6	M	14	29	19	F	13.5	26.5
7	M	13	28	20	F	13.5	24
8	M	15	29	21	F	15	23
9	M	15	28	22	F	15	26
10	M	14.8	29	23	F	14	26
11	M	15	28	24	M	14	28
12	M	14	27.5	25	M	14	28
13	F	15	24				

Table 5 : Difference body weight (b.w.) of two group of animals

	Mean weight in gm (experimental)	Mean weight in gm (control)	Difference of weight	p value
Day 28	13.97	12.04	1.93	<0.05
Day 75	26.870	26.870	0.398	>0.05

P value < 0.05 indicates statistical significance

Table 6: Volume and wt of kidneys of control mice at autopsy

Sr No	Wt of kidney (mg)			Volume of kidney (ml)			Sr No	Wt of kidney (mg)			Volume of kidney (ml)		
	Rt	Lt	Mean	Rt	Lt	Mean		Rt	Lt	Mean	Rt	Lt	Mean
1	220	195	207.5	0.2	0.2	0.20	14	165	170	167.5	0.16	0.17	0.165
2	172	159	165.5	0.18	0.17	0.175	15	159	167	163	0.16	0.16	0.16
3	165	162	163.5	0.17	0.17	0.17	16	185	156	170.5	0.18	0.16	0.17
4	169	159	164	0.17	0.17	0.17	17	173	165	169	0.16	0.16	0.16
5	163	182	172.5	0.17	0.19	0.18	18	167	159	163	0.16	0.15	0.155
6	174	172	173	0.17	0.17	0.17	19	173	162	167.5	0.16	0.16	0.16
7	167	167	167	0.17	0.17	0.17	20	170	192	181	0.17	0.19	0.18
8	183	172	177.5	0.18	0.17	0.175	21	185	165	175	0.18	0.16	0.17
9	170	191	180.5	0.16	0.19	0.175	22	158	153	155.5	0.15	0.15	0.15
10	176	159	167.5	0.17	0.15	0.16	23	169	156	162.5	0.17	0.15	0.16
11	173	167	170	0.17	0.17	0.17	24	174	172	173	0.17	0.17	0.17
12	179	183	181	0.18	0.18	0.18	25	179	182	180.5	0.18	0.18	0.18
13	165	181	173	0.16	0.18	0.17							

Mean wt of kidney in control mice: 171.62 mg, Mean of volume of kidney in control: 0.17 ml

Table 7: Volume and wt of kidneys of experimental mice on 75th day

Sr No	Wt of kidney (in mg)			Volume of kidney (in ml)			Sr No	Wt of kidney (in mg)			Volume of kidney (in ml)		
	Rt	Lt	Mean	Rt	Lt	Mean		Rt	Lt	Mean	Rt	Lt	Mean
1	123	128	125.5	0.16	0.2	0.175	14	157	142	149.5	0.16	0.15	0.155
2	113	121	117	0.11	0.17	0.154	15	134	162	148	0.14	0.18	0.160
3	156	149	152.5	0.18	0.19	0.185	16	154	159	156.5	0.16	0.16	0.160
4	141	200	170.5	0.16	0.21	0.185	17	149	153	151	0.15	0.16	0.155
5	167	170	168.5	0.17	0.18	0.175	18	152	156	154	0.15	0.16	0.155
6	121	139	130	0.15	0.14	0.145	19	157	148	152.5	0.15	0.15	0.150
7	145	162	153.5	0.17	0.18	0.175	20	143	154	148.5	0.15	0.15	0.150
8	134	146	140	0.14	0.15	0.145	21	139	136	137.5	0.14	0.14	0.140
9	144	151	147.5	0.16	0.15	0.155	22	161	134	147.5	0.18	0.14	0.160
10	154	142	148	0.16	0.14	0.150	23	156	147	151.5	0.16	0.14	0.150
11	152	146	179	0.16	0.16	0.160	24	145	152	148.5	0.16	0.15	0.155
12	149	156	152.5	0.17	0.18	0.175	25	165	151	158	0.17	0.17	0.170
13	146	159	152.5	0.15	0.17	0.160							

REFERENCES

1. Xiong JS, Branigam D, Li M. Deciphering the MSG controversy. *Int'l J Chin Exp Med* 2009; 2: 329-36.
2. Abdallah CG, Jiang L, DE Feyter HM, Fasula M, Krystal JH, Rothman DL. Glutamate metabolism in major depressive disorder. *Am J Psychiatr* 2014; 171: 1320-7.
3. Solomon U, Gabriel OO, Henry EO, Adrian TO, Anthony TE. Effect of monosodium glutamate on behavioural phenotypes, biomarkers of oxidative stress in brain tissues and liver enzymes in mice. *World J Neurosci* 2015; 5: 339-49.
4. Araujo TR, Freitas IN, Vettozazzi JF et al. Benefits of L-alanine or L-arginine supplementation against adiposity and glucose intolerance in monosodium glutamate-induced obesity. *Eur J Nutr* 2017; 56: 2069-80.
5. Bawaskar HS, Bawaskar PH, Bawaskar PH. Chinese restaurant syndrome. *Indian J Crit Care Med* 2017; 21: 49-50.
6. Obayashi Y, Nagamura Y. Does monosodium glutamate really cause headache?: A systematic review of human studies. *J Headache Pain* 2016; 17: 1-7.
7. Mondal M, Sarkar K, Nath PP, Paul G. Monosodium glutamate suppresses the female reproductive function by impairing the functions of ovary and uterus in rat. *Environ Toxicol* 2017; 33: 198-208.
8. Dong HV, Robbins WA. Ingestion of monosodium glutamate (MSG) in adult male rats reduces sperm count, testosterone, and disrupts testicular histology. *Nutrition Bytes* 2015; 19: 1-9.
9. Sharma A. Monosodium glutamate-induced oxidative kidney damage and possible mechanisms: A mini-review. *J Biomed Sci* 2015; 22: 1-6. doi: 93.10.1186/s12929-015-0192-5.
10. Redding TW, Schally AV, Arimura A, Wakabayashi I. Effect of monosodium glutamate on some endocrine functions. *Neuroendocrinology* 1971; 8: 245-55.
11. Trentini GP, Botticelli A, Botticelli CS. Effect of monosodium glutamate on the endocrine glands and on the reproductive function of the rat. *Fertil Steril* 1974; 25: 478-82.
12. Chatterjee TK. Handbook of laboratory mice and rats. Chatterjee KK Publisher 1993; 1st Ed, Calcutta 3-8.
13. Diniz YS, Fanandes AA, Compose KE, Mani F, Ribas BO, Novelli E. Toxicity of hypercaloric diet and monosodium glutamate: oxidative stress and metabolic shifting in hepatic tissue. *Food Chem Toxicol* 2004; 42: 313-9.
14. Hamaoka K, Kusunoki T. Morphological and cell proliferative study on the effects of visceral organs in monosodium L-glutamate-treated obese mice. *J Nutr Sci Vitaminol* 1986; 32: 395-411.
15. Talasaki Y. Studies on Brain lesions after administration of monosodium L-glutamate to mice. *Toxicology* 1978; 9: 307-18.
16. Olney JW and HO OI. Brain damage in infant mice following oral intake of glutamate, aspartate or cysteine. *Nature* 1970; 227: 609-11.
17. Pizzi WJ, Fabzlow DJ. Monosodium glutamate administration to the new born reduces reproductive ability in female and male mice. *Science* 1977; 196: 452-4.
18. Paul MV, Abhilash N, Varghese M, Alex M, Nait RH. Protective effects of alpha tocopherol against oxidative stress related to nephro toxicity by monosodium glutamate in rats. *Toxicol Mech Methods* 2012; 22: 625-30.